Clinical Evaluation of a Nutraceutical Diet as an Adjuvant to Pharmacological Treatment in Dogs Affected by Epiphora

Simona Destefanis^{2*} Daniela Giretto^{3*} Maria C Muscolo^{4*} Sara Centenaro^{5*} Gianandrea Guidetti⁵ Sergio Canello⁶

¹Clinica Veterinaria Porta Venezia, Milan, Italy
²Clinica Veterinaria Cartesio, Milan, Italy
³Ambulatorio Veterinario Canonica, Milan, Italy
⁴Research and Development Department, SANYpet S.p.a., Padua, Italy
⁵Research and Development Department, Forza10 USA Corp., Orlando (FL), USA
(*) corresponding author: Sara Centenaro, DVM, SANYpet S.p.a.

(*) corresponding author: Sara Centenaro, DVM, SANYpet S.p.a., Research and Development Department, Via Austria 3, Bagnoli di Sopra, 35023 Padua, Italy; Tel. +390429785401, mail. sarac@forza10.com

KEY WORDS: epiphora, nutraceutical diet, Schirmer tear test-1, conjunctival inflammation, corneal keratinization and blepahritis

ABSTRACT

Epiphora is defined as tear overflow due to impaired tear drainage by way of the nasolacrimal duct. We evaluated a combined therapeutic approach for epiphora based on drug and a commercially available nutraceutical diet administration over a 30 days period in dogs poorly responsive or unresponsive to the only immune-suppressive treatment.

Forty-five client-owned household dogs of different breeds (19 females and 31 males) and aged 6.5 years were enrolled. Schirmer tear test-1, conjunctival inflammation, corneal keratinization and blepahritis were evaluated before and at the end of the evaluation. Schirmer's test value significantly decreased from 22.96 ± 0.37 mm, at T0 to 18.86 ± 0.24 mm, at T30 (***p < 0.001), conjunctival inflammation significantly decreased from 1.30 ± 0.11 , at T0 to $0.14 \pm$ 0.04 at T30 (***p < 0.001), corneal keratinization significantly decreased from a T0 value of 0.17 ± 0.05 to a T30 value of $0.07 \pm$ 0.03 (*p < 0.05) and blepharitis significantly decreased from 0.64 ± 0.1 , at T0 to $0.03 \pm$ 0.02 at T30 (***p < 0.001).

This clinical evaluation represents the first evidence of the usefulness of a specific nutraceutical diet as a reliable tool to improve pharmacological treatment of epiphora.

INTRODUCTION

Epiphora is defined as tear overflow because of impaired tear drainage by way of the nasolacrimal duct.¹ It is a fairly common problem in some of the smaller breeds, such *Figure 1.* Schematic representation of clinical signs trend during the 30 days evaluation period (*p < 0.05, **p < 0.01, ***p < 0.001)

as Bichon Frisé. Maltese Terrier. Miniature and Toy Poodle, and Tibetan Spaniel, where it's particularly evident due to their pale coats, since tears stain them a rustv brown. The onset of this kind of condition is generally observed from 2-3 months of age onwards, and it is usually bilateral.2 Predisposing features are:

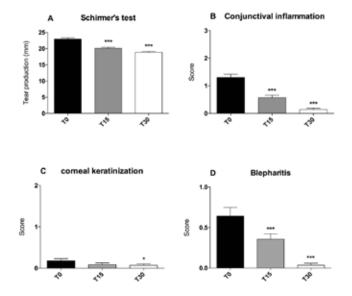

- shallow orbit with a prominent globe
- close apposi-

tion of the eye-

lids to the globe, resulting in a shallow lacrimal lake that limits lacrimal drainage

- medial lower eyelid entropion
- misplacement of the lower punctum without medial lower eyelid entropion
- hair at the medial canthus, of both the eyelids and the lacrimal caruncle, tends to impinge on the ptf, thus keeping tears from flowing in the lacrimal duct.

We aimed to evaluate a combined therapeutic approach for epiphora based on the classical drug administration and the use of a commercially available nutraceutical diet in dogs where the only immune-suppressive treatment resulted poorly responsive or ineffective to control the ocular symptoms. The nutraceutical diet consisted in a mixed formula of fish meal and rice, as a single source of carbohydrates, and botanical extracts including Aloe vera, Astaxanthin (from Hematococcus pluvialis), bioflavonoids, Curcuma longa, Ribes nigrum, Vitis vinifera, and Omega3-Omega6 fatty acids ratio of 1:3.

MATERIALS AND METHODS

Forty-five client-owned household dogs (19 females and 31 males) aged 6.5 (average) of different breeds were enrolled in this evaluation. Dogs were fed the nutraceutical diet for a 30-day period. Both eyes of each dog were photographed at each visit, and clinical signs according to the scores proposed by Moore et al.3 Conjunctival inflammation (0-3):

- 0 = normal conjunctiva
- 1 = mild hyperaemia without chemosis
- 2 = moderate hyperemia with mild chemosis

• 3 = intense hyperaemia with moderate to severe chemosis;Corneal keratinization (0-2): 0 = none, 1 = mild opacity, 2 = moderate opacity. Ophthalmic examinations included also slit-lamp biomicroscopy (Kowa Optimed Inc SL-14 Slit Lamp, Kowa Optimed, Europe Ltd, Berkshire, UK), funduscopic examination (Heine Omega 180 Binocular Indirect Ophthalmoscope, HEINE Optotechnik, Herrsching, Germany), and fluorescein dye staining (fluorescein 0.5% collyre unidose TVM, Laboratoires TVM, Lempdes, France), and Schirmer tear test-1 (STT-1) (Dina Strip Schirmer-Plus Dina-Hitex) on 90 eyes (two for each dog).⁴

The recommendations of the ARRIVE guidelines in animal research were consulted and considered.⁵

Statistical Analysis

Data were analysed using GraphPad Prism 6 software (GraphPad Software, Inc., La Jolla, CA, USA). All data are presented as the means \pm standard error of the mean and were first checked for normality test using the D'Agostino-Pearson normality test. Differences in Schirmer's test, conjunctival inflammation. corneal keratinization, and blepharitis before and at the end of evaluation period were analyzed using a one-way analysis of variance (ANOVA) followed by Turkey multiple

Figure 2. Graphical representation of eyes improvement before (A, C, E) and after (B, D, F) 1 month of the nutraceutical diet supplementation

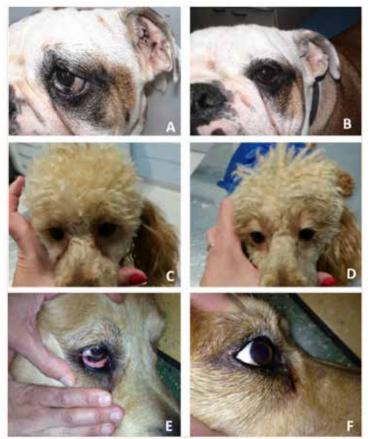

comparisons test. A p < 0.05 was considered significant.

RESULTS

Schirmer's test value significantly decreased from 22.96 ± 0.37 mm, at T0, to 20.09 ± 0.33 mm (***p < 0.001) at T15, to 18.86 ± 0.24 mm, at T30 (***p < 0.001). The same trend was observed for the clinical signs. More in details, conjunctival inflammation significantly decreased from 1.30 ± 0.11 , at T0, to 0.57 ± 0.08 (***p < 0.001), at T15, to 0.14 ± 0.04 at T30 (***p < 0.001). Corneal keratinization significantly decreased from a T0 value of 0.17 ± 0.05 to a T30 value of 0.07 ± 0.03 (*p < 0.05). As to blepharitis score, a significant decrease from 0.64 ± 0.1 , at T0, to 0.35 ± 0.06 (***p < 0.001), at T15,

Intern J Appl Res Vet Med • Vol. 15, No. 2, 2017.

to 0.03 ± 0.02 at T30 (***p < 0.001) was observed.

DISCUSSION

To the best of our knowledge, this clinical evaluation represents first study that proposed the use of a specific nutraceutical diet as a reliable tool to improve pharmacological treatment of epiphora. The nutraceutical approach significantly decreased the eye's tear production, and clinically ameliorated the conjunctival inflammation status, the corneal keratinization and blepharitis in dogs poorly responsive or unresponsive to gold standard pharmacological therapy of epiphora.

The decreased STT-1 level in response to the nutraceutical diet was in agreement with what previously reported by Saito et al, who compared mean tear production in dogs with and without epiphora.¹ Although we are unaware of the possible action mechanism exerted by botanicals present in the nutraceutical diet, we hypothesize a synergic action with raw materials in modulating functional and mechanical disorders, which are among the causes of epiphora.¹ According to literature reports, Aloe vera was observed to exert a positive effect on corneal epithelial cells speeding epithelization decreasing fibrosis in vitro.⁶ Moreover, it represents an alternative treatment of ocular surface of squamous dysplasia in humans.⁷

Several studies highlighted the effect of Astaxanthin from Haematococcus pluvialis and caroitenoids in reducing retinal oxidative stress in different animal models.8-10 In particular, Astaxanthin and carotenoids can attenuate the apoptosis of retinal ganglion cells in rats affected by diabetic retinopathy, representing an alternative drug to treat this pathology, and can limit UVB damages.¹¹⁻¹³ Curcumin, the major curcuminoid contained in Curcuma longa, has been largely used for preventing or treating several disease including, ocular ones. Various studies investigate multiple positive effects of this active substance, such as anti-inflammatory, antioxidant and anti-angiogenetic.14,15 Moreover, Curcumin seams to affect the expression of genes inhibiting the expression of oncogenes in tumor cells in human models.^{16,17} Ribes nigrum is a perennial shrub rich in anthocyans, flavonols, phenolic acids, and polyunsaturated fatty acids.

A plethora of studies have been related the use of Ribes nigrum with the reduction of hypertension and other cardiovascular-associated illnesses and neurodegenerative and ocular diseases.^{18,19} Vitis vinifera is known worldwide for its medicinal values including ocular promotion. It contains polyphenols that can attenuate ocular inflammation in humans and animal models.^{20,21}

We also hypothesize that the inflammatory status that typically characterizes such conditions could be also fostered by the presence of toxic compounds, including antibiotics, even more present and concentrated within pet and human food chain.²²⁻²⁹ In fact, pet food production mainly relies on poultry meal,³⁰ with a bone inclusion rate of 20-30%, and dragging all those compounds with a high affinity for calcium, in particular oxytetracycline,²⁴ which has been demonstrated to be cytotoxic, genotoxic, and proinflammatory in vitro.^{23,25,27}

It is quite puzziling how, although Food and Drug Administration³¹ and World Health Organization³² established maximum residue limits in foods, antibiotic residues in foods are present.³³ Unfortunately, this is due to the lack of detailed regulations concerning the antibiotic concentration in bones,³⁴ which are one of the source of pet and human, eg, wurstel and food. This might explain the onset of ocular manifestations in our cohort of dogs as well as their rapid disappearance after a simple diet supplementation. Moreover, the significant and rapid improvement of symptoms of dogs involved in this clinical evaluation after diet supplementation is in agreement with that observed by Mazzeranghi et al in cats affected by cutaneous adverse food reactions.24

Although we are aware that this work would benefit of further in vitro evaluations including immunological profile and serum oxytetracycline evaluation to clearly correlate symptoms onset and disappearance, it introduces a serious warning concerning the presence of toxic compounds in pet and human food and their contribution to the etiopathogenesis of certain clinical conditions.

STATEMENT OF AUTHORSHIP

The authors hereby certify that all work contained in this article is original. The authors claim full responsibility for the contents of the article.

CONFLICT OF INTEREST

The authors confirm that they do not have any conflict of interest

REFERENCES

1. Saito A, Kotani T. Tear production in dogs with epiphora and corneal epitheliopathy. *Vet Ophthal*-

mol. 1999;2(3):173-8.

- 2. Turner SM. Small Animal Ophthalmology: Elsevier Saunders; 2008.
- 3. Moore CP, McHugh JB, Thorne JG, Phillips TE. Effect of cyclosporine on conjunctival mucin in a canine keratoconjunctivitis sicca model. Invest *Ophthalmol Vis Sci.* 2001;42(3):653-9.
- Destefanis S, Giretto D, Muscolo MC, Di Cerbo A, Guidetti G, Canello S, et al. Clinical evaluation of a nutraceutical diet as an adjuvant to pharmacological treatment in dogs affected by Keratoconjunctivitis sicca. BMC Vet Res. 2016;12(1):214.
- Kilkenny C, Browne WJ, Cuthill IC, Emerson M, Altman DG. Improving bioscience research reporting: the ARRIVE guidelines for reporting animal research. *Osteoarthritis Cartilage*. 2012;20(4):256-60.
- Curto EM, Labelle A, Chandler HL. Aloe vera: an in vitro study of effects on corneal wound closure and collagenase activity. *Vet Ophthalmol.* 2014;17(6):403-10.
- Damani MR, Shah AR, Karp CL, Orlin SE. Treatment of ocular surface squamous neoplasia with topical Aloe vera drops. *Cornea*. 2015;34(1):87-9.
- Yeh PT, Huang HW, Yang CM, Yang WS, Yang CH. Astaxanthin Inhibits Expression of Retinal Oxidative Stress and Inflammatory Mediators in Streptozotocin-Induced Diabetic Rats. *PLoS One*. 2016;11(1):e0146438.
- Lien EL, Hammond BR. Nutritional influences on visual development and function. *Prog Retin Eye Res.* 2011;30(3):188-203.
- Bian Q, Gao S, Zhou J, Qin J, Taylor A, Johnson EJ, et al. Lutein and zeaxanthin supplementation reduces photooxidative damage and modulates the expression of inflammation-related genes in retinal pigment epithelial cells. *Free Radic Biol Med.* 2012;53(6):1298-307.
- Dong LY, Jin J, Lu G, Kang XL. Astaxanthin attenuates the apoptosis of retinal ganglion cells in db/db mice by inhibition of oxidative stress. Mar Drugs. 2013;11(3):960-74.
- Lennikov A, Kitaichi N, Fukase R, Murata M, Noda K, Ando R, et al. Amelioration of ultravioletinduced photokeratitis in mice treated with astaxanthin eye drops. *Mol Vis.* 2012;18:455-64.
- Silvan JM, Reguero M, de Pascual-Teresa S. A protective effect of anthocyanins and xanthophylls on UVB-induced damage in retinal pigment epithelial cells. *Food Funct*. 2016;7(2):1067-76.
- Liu XF, Hao JL, Xie T, Mukhtar NJ, Zhang W, Malik TH, et al. Curcumin, A Potential Therapeutic Candidate for Anterior Segment Eye Diseases: A Review. *Front Pharmacol.* 2017;8:66.
- Pescosolido N, Giannotti R, Plateroti AM, Pascarella A, Nebbioso M. Curcumin: therapeutical potential in ophthalmology. *Planta Med.* 2014;80(4):249-54.
- Sreenivasan S, Thirumalai K, Krishnakumar S. Expression profile of genes regulated by curcumin in Y79 retinoblastoma cells. *Nutr Cancer*. 2012;64(4):607-16.
- 17. Sreenivasan S, Krishnakumar S. Synergistic Effect

of Curcumin in Combination with Anticancer Agents in Human Retinoblastoma Cancer Cell Lines. *Curr Eye Res.* 2015;40(11):1153-65.

- Gopalan A, Reuben SC, Ahmed S, Darvesh AS, Hohmann J, Bishayee A. The health benefits of blackcurrants. *Food Funct*. 2012;3(8):795-809.
- Yoshida K, Ohguro I, Ohguro H. Black currant anthocyanins normalized abnormal levels of serum concentrations of endothelin-1 in patients with glaucoma. *J Ocul Pharmacol Ther*. 2013;29(5):480-7.
- Ha JH, Shil PK, Zhu P, Gu L, Li Q, Chung S. Ocular inflammation and endoplasmic reticulum stress are attenuated by supplementation with grape polyphenols in human retinal pigmented epithelium cells and in C57BL/6 mice. *J Nutr.* 2014;144(6):799-806.
- Natarajan SB, Hwang JW, Kim YS, Kim EK, Park PJ. Ocular promoting activity of grape polyphenols-A review. *Environ Toxicol Pharmacol.* 2017;50:83-90.
- Di Cerbo A, Canello S, Guidetti G, Laurino C, Palmieri B. Unusual antibiotic presence in gym trained subjects with food intolerance; a case report. *Nutr Hosp.* 2014;30(2):395-8.
- Di Cerbo A, Palatucci AT, Rubino V, Centenaro S, Giovazzino A, Fraccaroli E, et al. Toxicological Implications and Inflammatory Response in Human Lymphocytes Challenged with Oxytetracycline. *J Biochem Mol Toxicol*. 2016;30(4):170-7.
- Mazzeranghi F, Zanotti C, Di Cerbo A, Verstegen JP, Cocco R, Guidetti G, et al. Unespected High Concentration Of Antibiotic Residues In Sera Of Cats With CAFR. Polish Journal of Veterianry Science. 2017;20(2):10.5601/jelem.2017.22.1.814.
- Odore R, De Marco M, Gasco L, Rotolo L, Meucci V, Palatucci AT, et al. Cytotoxic effects of oxytet-racycline residues in the bones of broiler chickens following therapeutic oral administration of a water formulation. *Poult Sci.* 2015;94(8):1979-85.
- Guidetti G, Di Cerbo A, Giovazzino A, Rubino V, Palatucci AT, Centenaro S, et al. In Vitro Effects of Some Botanicals with Anti-Inflammatory and Antitoxic Activity. *J Immunol Res.* 2016;2016:5457010.
- Gallo A, Landi R, Rubino V, Di Cerbo A, Giovazzino A, Palatucci AT, et al. Oxytetracycline induces DNA damage and epigenetic changes: a possible risk for human and animal health? PeerJ. 2017;5:e3236.
- Sechi S, Di Cerbo A, Canello S, Guidetti G, Chiavolelli F, Fiore F, et al. Effects in dogs with behavioural disorders of a commercial nutraceutical diet on stress and neuroendocrine parameters. *Vet Rec.* 2017;180(1):18.
- Palmieri B, Di Cerbo A, Laurino C. Antibiotic treatments in zootechnology and effects induced on the food chain of domestic species and, comparatively, the human specie. *Nutr Hosp.* 2014;29(6):1427-33.
- Maine IR, Atterbury R, Chang KC. Investigation into the animal species contents of popular wet pet foods. *Acta Vet Scand*. 2015;57:7.
- 31. Headquarters FaAOF. Maximum Residue Limits

for Veterinary Drugs in Foods. . 2012. In: Codex Alimentarius Commission 35th Session [Internet]. ftp://ftp.fao.org/codex/weblinks/MRL2_e_2012. pdf.; [1-40].

- 32. Agency UEP. Food and Drugs. PART 556 -Tolerances for residues of new animal drugs in food. Subpart B-Specific Tolerances for Residues of New Animal Drugs. 2014. In: Electronic code of federal regulations (eCFR) [Internet]. http://www.ecfr. gov/.
- Graham F, Paradis L, Begin P, Paradis J, Babin Y, Des Roches A. Risk of allergic reaction and sensitization to antibiotics in foods. *Ann Allergy Asthma Immunol.* 2014;113(3):329-30.
- 34. Communities TCotE. amending Annexes I and III to Council Regulation (EEC) No 2377/90 laying down a Community procedure for the establishment of maximum residue limits of veterinary medicinal products in foodstuffs of animal origin. Official Journal of the European Communities; 1996.